

Tooth Abscess Relief - Your Tooth Abscess Reliever - what can i use for a tooth infection



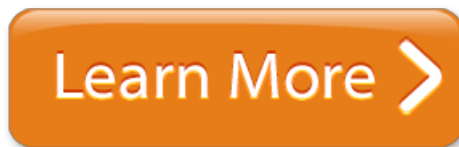

Tooth abscess symptoms, causes and treatments - Dentaly DIY remedies for tooth (root) and gum abscesses & pus-filled jaw ... What to Do When You Have an Abscessed Tooth - Verywell Abscessed Tooth Pain | Tooth Abscess Pain Relief Abscessed Tooth -- Symptoms, Causes, Treatment - WebMD Abscessed Tooth -- Symptoms, Causes, Treatment - WebMD Tooth abscess symptoms, causes and treatments - Dentaly 11 Effective Home Remedies For Abscess Tooth - Home Remedies ... May 3, 2008 · Like so many here my infection started as a niggling pain in my bottom left first molar. I am due to have a root canal on this tooth in 2 weeks time but the next day the little niggler had exploded into unmanageable pain cutting off ... Dental abscess - NHS.UK This type of abscess shows up at the tip of the tooth's root. Then it spreads to the surrounding bone. Most abscesses are painful, so people usually seek treatment right away. Sometimes the infection causes little or no pain. If an abscess is not ... Dental abscess - NHS.UK Abscessed Tooth Symptoms, Treatment, Home Remedy & Pain 11 Effective Home Remedies For Abscess Tooth - Home Remedies ... Dental abscess - NHS.UK Heal Your Tooth Abscess / Dental Infection ... - Cure Tooth Decay Tooth abscesses can be naturally healed with food. This page also contains dietary and topical herbal tips to heal your teeth stop dental infections quickly

without antibiotics. Abscessed Tooth Pain | Tooth Abscess Pain Relief Learn about the various forms of abscess including tooth abscess and gum abscess as well as how you can work to prevent them. ... The buildup of pressure causes the pain of an abscess. Draining the abscess through a fistula reduces the ... Natural and home DIY remedies for successfully treating and healing tooth and gum abscesses, incl. three personal abscess cure testimonials. May 3, 2008 · Like so many here my infection started as a niggling pain in my bottom leftmost molar. I am due to have a root canal on this tooth in 2 weeks time but the next day the little niggle had e